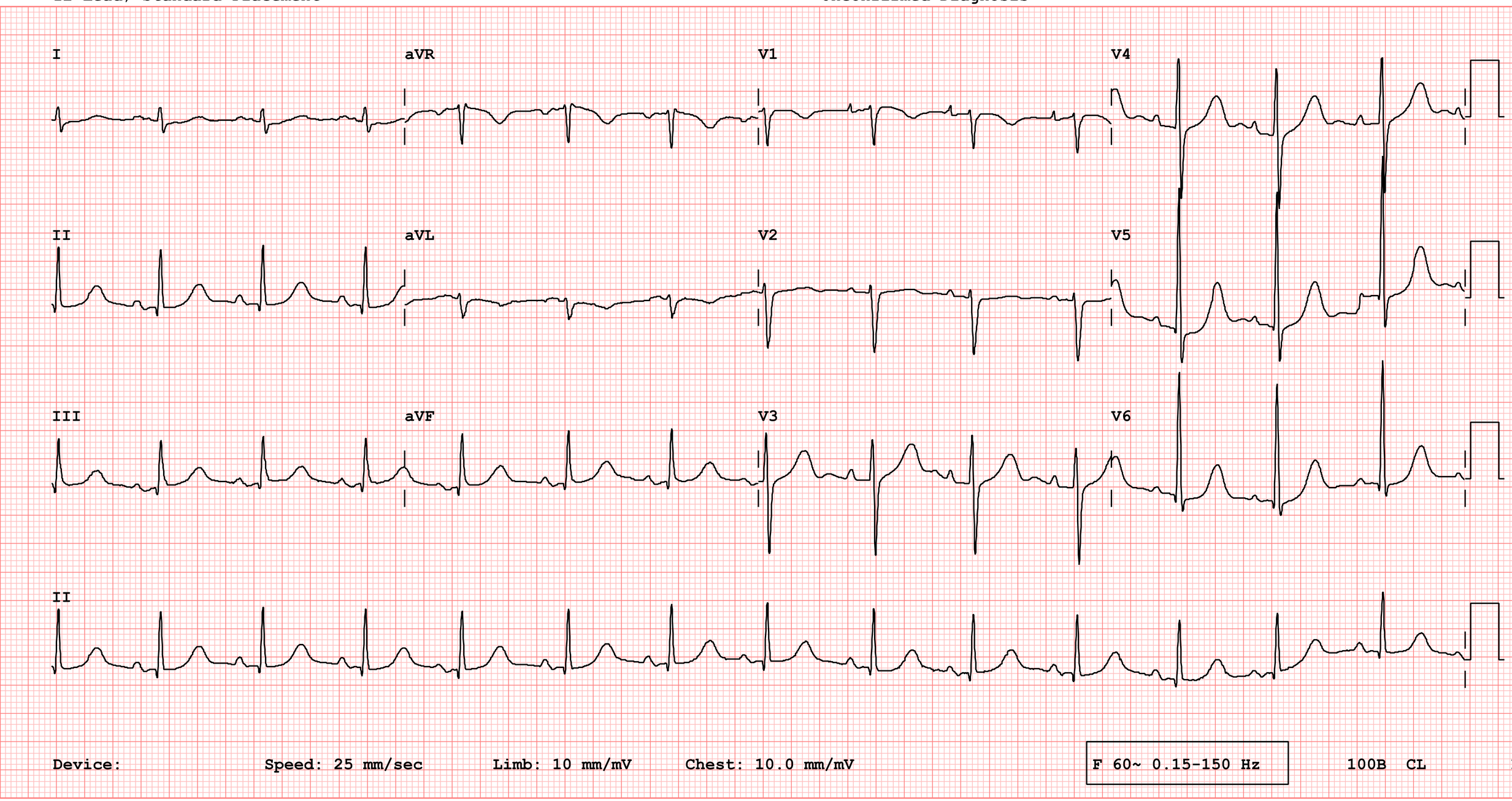
YELIKATTE RAJAMMA 28/04/2024 10:29:37

78 Years Female SRINIVASA HEART CENTRE,HNK,WGL.

Rate	83	. SINUS RHYTHM	normal P axis, V-rate 50- 99
RR	723	. BORDERLINE RIGHT AXIS DEVIATION	QRS axis (81, 90)
PR	167	. CONSIDER LEFT VENTRICULAR HYPERTROPHY	(S V1/V2+R V5/V6) >3.25mV
QRSD	89	. BORDERLINE PROLONGED QT INTERVAL	QTc >485mS
QT	420		
QTcB	494		
QTcF	468		
--AXIS--			
P	-1		
QRS	86		
T	81		

- ABNORMAL ECG -

12 Lead; Standard Placement Unconfirmed Diagnosis



Device: Speed: 25 mm/sec Limb: 10 mm/mV Chest: 10.0 mm/mV F 60~ 0.15-150 Hz 100B CL P?